



PATIENT PRESENTING CLINICAL SIGNS

Olive Rhodes History: Acute onset lethargy, vomiting, anorexia, and abnormal behavior.

SPECIES Physical Examination: N/A.

Feline Urinalysis: N/A.

BREED CBC: Severe lymphocytosis.

DSH Serum Biochemistry: FeLV/FIV negative.

Radiographic Findings: N/A.

SEX ULTRASONOGRAPHIC EXAMINATION OF THE ABDOMEN

Female **Urinary System**

Age Full urinary bladder a normal thickness and appearance of the rest of the wall. Normal anechoic urine with no sediment or uroliths present.

8 months Normal trigone area, proximal urethra (0.2 cm) and iliac blood vessels.

WEIGHT Normal iliac lymph nodes. Ureters not visualized.

6 # Normal size (left 3.8 cm, right 3.5 cm), echogenic appearance, cortico-medullary differentiation, pelvis, and capsule.

INTERPRETED BY **Reproductive System**

Remo Lobetti, BVSc, MMedVet (Med), PhD, Dipl. ECVIM
N/A.

IMAGING PERFORMED BY **Adrenal Glands**

Sonya Myers, DVM Normal position, shape, echogenic appearance, and size. Left 0.48 cm, right 0.43 cm.

HOSPITAL NAME **Spleen**

Oviedo Veterinary Care and Emergency Normal size (0.8 cm) and echogenic appearance. Smooth homogenous parenchyma, regular capsule, and normal vasculature. No inflammatory, neoplastic, infarction, or infiltrative changes evident.

REFERRING VET **Liver**

Dr Caja Normal size, echogenic appearance, portal markings, and regular curvilinear capsule. No nodules or masses evident.

INVOICE **Gall bladder**

304113 Full containing normal anechoic bile. Normal thickness and echogenic appearance of the wall. Normal bile duct (0.1 cm).

DATE

4/12/23


PATIENT *Gastrointestinal*

Olive Rhodes Normal appearance of the stomach, duodenum, small intestine, ileo-cecal junction, and colon with no loss of layering, normal wall thickness (stomach 0.21 cm, duodenum 0.19 cm, jejunum 0.155 cm, colon 0.12 cm) and peristalsis, and no distension of the lumen.

SPECIES

Feline

Pancreas
BREED

DSH

Normal size (left 0.6 cm, right 0.3 cm) and echogenic appearance. Regular capsule. Normal echogenic appearance of the mesentery and fat surrounding the pancreas.

SEX

Female

Free Abdomen

Mesenteric lymphadenomegaly (up to 0.3 x 1.4 cm in size) with a normal shape and echogenic appearance.

No ascites evident.

Age

8 months

ULTRASONOGRAPHIC FINDINGS

Primary Findings:

WEIGHT

6 #

- Mesenteric lymphadenomegaly.
- None.

Secondary Findings:

- None.

INTERPRETED BY

Remo Lobetti, BVSc,
MMedVet (Med), PhD, Dipl.
ECVIM

INTERPRETATION OF THE FINDINGS & FURTHER RECOMMENDATIONS

Etiologies for the lymph nodes would be age-related, reactive, and lymphadenitis with neoplasia an unlikely differential diagnosis.

Further assessment would be CBC review by a clinical pathologist and possibly flow cytometry and FNA cytology of the lymph nodes.

Specific therapy would be dependent on an etiological diagnosis.

IMAGING PERFORMED BY

Sonya Myers, DVM

HOSPITAL NAME

Oviedo Veterinary Care and
Emergency

REFERRING VET

Dr Caja

INVOICE

304113

DATE

4/12/23



PATIENT

Olive Rhodes

SPECIES

Feline

BREED

DSH

SEX

Female

Age

8 months

WEIGHT

6 #

IMAGES

Mesenteric lymph node



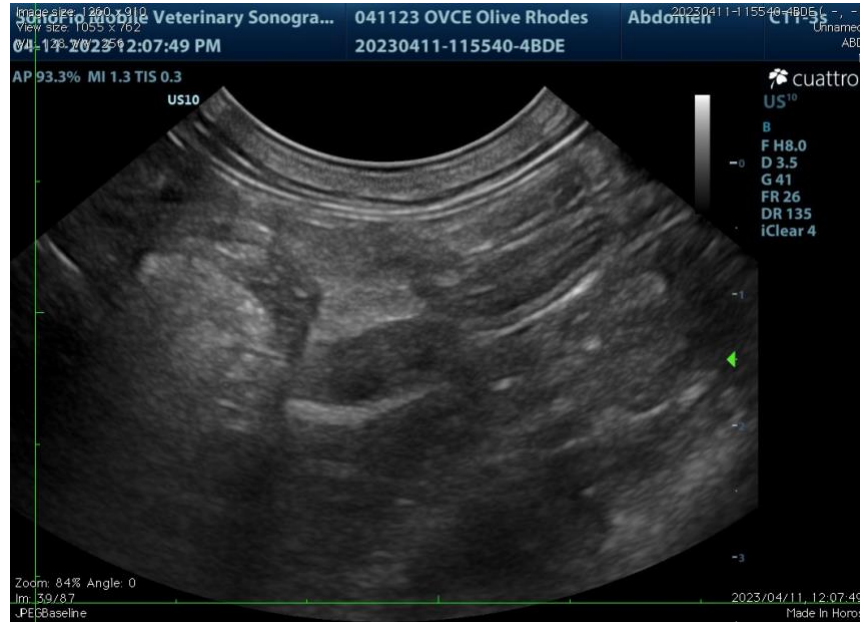

INTERPRETED BY

Remo Lobetti, BVSc,
 MMedVet (Med), PhD, Dipl.
 ECVIM

The information and recommendations provided are based on the images presented by the referring veterinarian. No evaluation can be communicated regarding pathology that was not visible in the image/video clips provided.

IMAGING PERFORMED BY

Sonya Myers, DVM

Thank you for this referral. If the clinical or image interpretation does not parallel your findings or if I can be of any further assistance, please contact me.

HOSPITAL NAME

Oviedo Veterinary Care and
 Emergency

Remo Lobetti, BVSc, MMedVet (Med), PhD, Dipl. ECVIM (Internal Medicine)
rlobetti@mweb.co.za

REFERRING VET

Dr Caja

INVOICE

304113

DATE

4/12/23